FIG.1



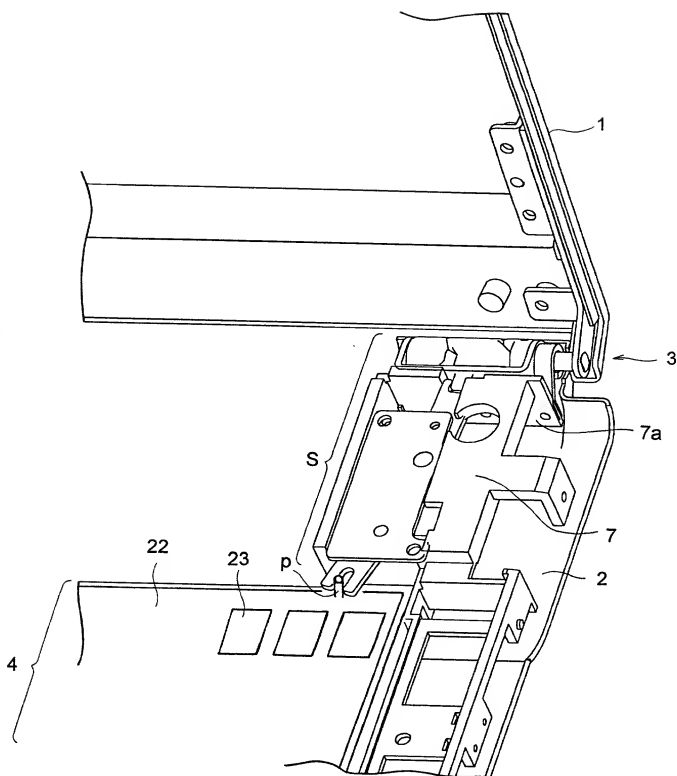

Case	Age	Sex	Occupation	Duration of illness	Site of lesion	Pathological changes	Microscopic findings	Diagnosis
1	25	Male	Farmer	10 years	Right lower leg	Chronic ulcer	Ulcer with fibrinous exudate and granulation tissue	Chronic ulcer
2	35	Female	Housewife	5 years	Left lower leg	Chronic ulcer	Ulcer with fibrinous exudate and granulation tissue	Chronic ulcer
3	45	Male	Farmer	15 years	Right lower leg	Chronic ulcer	Ulcer with fibrinous exudate and granulation tissue	Chronic ulcer
4	55	Female	Housewife	10 years	Left lower leg	Chronic ulcer	Ulcer with fibrinous exudate and granulation tissue	Chronic ulcer
5	65	Male	Farmer	20 years	Right lower leg	Chronic ulcer	Ulcer with fibrinous exudate and granulation tissue	Chronic ulcer
6	75	Female	Housewife	15 years	Left lower leg	Chronic ulcer	Ulcer with fibrinous exudate and granulation tissue	Chronic ulcer

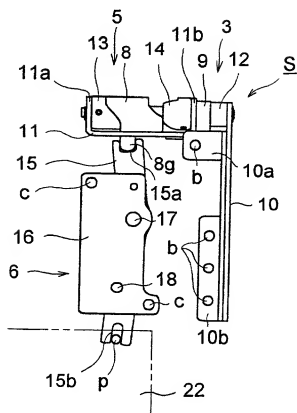

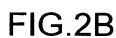

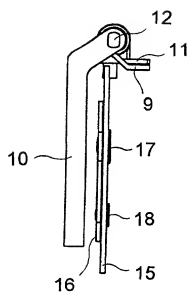

FIG.2C

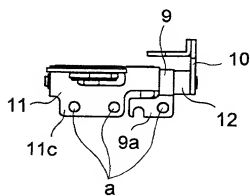

FIG.3

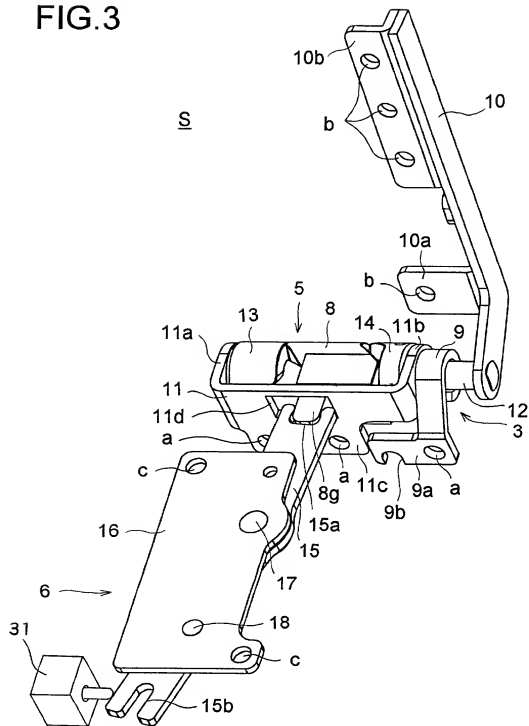

FIG.4A

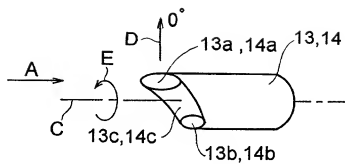

FIG.4B

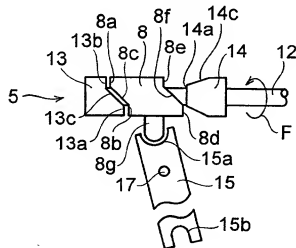

FIG.4C

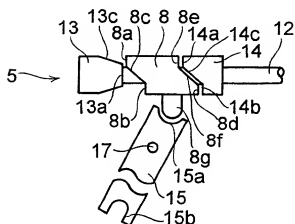

FIG.4D

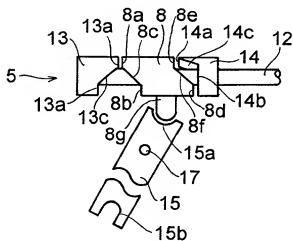

FIG.5A

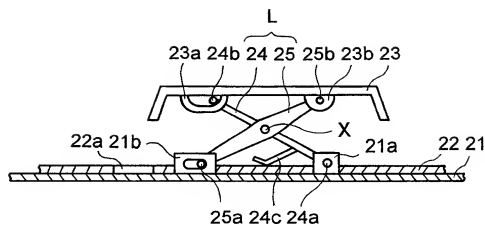

FIG.5B

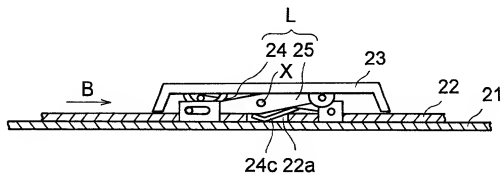

FIG.6

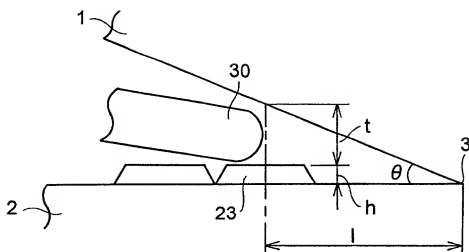

FIG.7

